

International Journal of Gerontology

journal homepage: http://www.sgecm.org.tw/ijge/



Medical Imagery

Aortic Mycotic Aneurysm Associated with Deltoid Muscle Abscess

Po-Chen Lin a,b,c,d,e * Sung-Yuan Hu

^a Department of Emergency Medicine, Taichung Veterans General Hospital, Taichung, Taiwan, ^b School of Medicine, Chung Shan Medical University, Taichung, Taiwan, ^c Institute of Medicine, Chung Shan Medical University, Taichung, Taiwan, ^d School of Medicine, National Yang-Ming University, Taipei, Taiwan, ^e Department of Nursing, College of Health, National Taichung University of Science and Technology, Taichung, Taiwan

ARTICLEINFO

Accepted 6 January 2020

Medical imagery

A 77-year-old hypertensive woman had, 2 weeks ago, received a local injection of denosumabor at her shoulder for osteoporosis treatment. She presented episodic fever and prior to this admission, had developed a progressive painful swelling at her left shoulder lasting for a week, and chest tightness lasting for three days. Computed tomography of aorta (Figure 1) disclosed a deltoid muscle abscess (DMA) and aortic mycotic aneurysm (AMA). Incision and drainage of DMA was performed. Cultures of blood and abscess showed the presence of oxacillin-sensitive *Staphylococcus aureus* (SA). Oxacillin (2 gram) was therefore given prescribed every 6 hours for 4 weeks. A thoracic endovascular graft was given to land at zone 4. She was discharged on the 36th hospital day.

Serious skin infections in postmenopausal women with denosumabor-treated osteoporosis include cellulitis and erysipelas (0.3%), bacterial infection (< 0.1%), staphylococcal infection (< 0.1%), and subcutaneous abscess (0%). DMA associated with local injection is rare. Only 0.4% of patients receiving intramuscular injections develop complications and the most common one is abscess formation.² The incidence of concurrent soft tissue infection in AMA is 9.3% in a European multicenter study.³ SA is the most common microorganism found in infections of pyogenic skin and soft tissues. ² SA was isolated in 20% and 56% of the AMA patients in two studies. Endovascular graft repair successfully excluded the AMA in these patients.^{3,4} Musculoskeletal infections associated with AMA are caused by direct invasions due to the proximity of the iliopsoas muscle to the abdominal aorta. In the present case, DMA of SA might be the result of local injection with the needle contaminated with skin flora or bacteria of DMA, which by entry to the blood stream led to a transient bacteremia. The bacteria then inoculated the aortic wall through the vasa vasorum. AMA likely occurred through some local suppurative processes. The application of antibiotics and eradicating infected tissue followed by graft replacement are mandatory for AMA. Minimal invasive endovascular graft is an alternative mandatory ap-

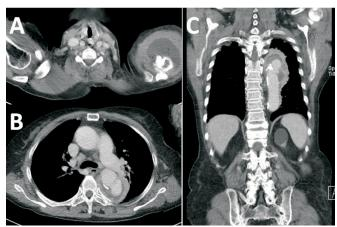

Figure 1. Axial view of computed tomography (CT) of aorta depicting a hypodense lesion with air-pockets within the deltoid muscle (A). Axial and coronal views of CT demonstrating an irregular-shaped wall of descending aorta with fluid accumulation and periaortic soft tissue mass (B and C).

proach. When blood culture results are available, based on the results of culture and sensitivity of microorganisms, various durations of intravenous antibiotics are administered before endovascular graft repair. 5,6

Acknowledgments

We are grateful for the tremendous efforts of radiological technicians, cardiovascular surgeons, and staffs of intensive care unit in the clinical diagnosis and management of this patient.

Funding

This work was supported by grants from the Taichung Veterans General Hospital (Grant numbers: TCVGH-109 7202C). The funder had no role in the study design, data collection and analysis, decision to publish, or preparation of the manuscript.

Conflict of interest

The authors declared no conflicts of interest.

^{*} Corresponding author. No. 1650, Taiwan Boulevard Sect. 4, Taichung 40705, Taiwan. E-mail address: song9168@pie.com.tw (S.-Y. Hu)

Consent

This study was approved by the Institutional Review Board of Taichung Veterans General Hospital (No. CE19152A).

Contributions

P.C. Lin and S.Y. Hu performed primary survey, computed tomography of aorta, and resuscitation at the emergency department. P.C. Lin and S.Y. Hu wrote the manuscript. S.Y. Hu prepared the radiological pictures. All the authors revised the manuscript.

References

1. Watts NB, Roux C, Modlin JF, et al. Infections in postmenopausal women

- with osteoporosis treated with denosumabor placebo: Coincidence or causal association? *Osteoporos Int.* 2012;23:327–337.
- Grant S, Dearing J, Ghosh S, et al. Necrotizing myositis of the deltoid following intramuscular injection of anabolic steroid. *Int J Infect Dis.* 2010;14:e823–e824.
- Sörelius K, Mani K, Björck M,et al. Endovascular treatment of mycotic aortic aneurysms: A European multicenter study. Circulation. 2014;130: 2136–2142.
- Lew WK, Rowe VL, Cunningham MJ, et al. Endovascular management of mycotic aortic aneurysms and associated aortoaerodigestive fistulas. *Ann Vasc Surg*. 2009;23:81–89.
- Huang YK, Chen CL, Lu MS, et al. Clinical, microbiologic, and outcome analysis of mycotic aortic aneurysm: The role of endovascular repair. Surg Infect (Larchmt). 2014;15:290–298.
- 6. Razavi MK, Razavi MD. Stent-graft treatment of mycotic aneurysms: A review of the current literature. *J Vasc Interv Radiol*. 2008;19:S51–S56.